GANDRA SATYANARAYANA 17/10/2020 10:57:44

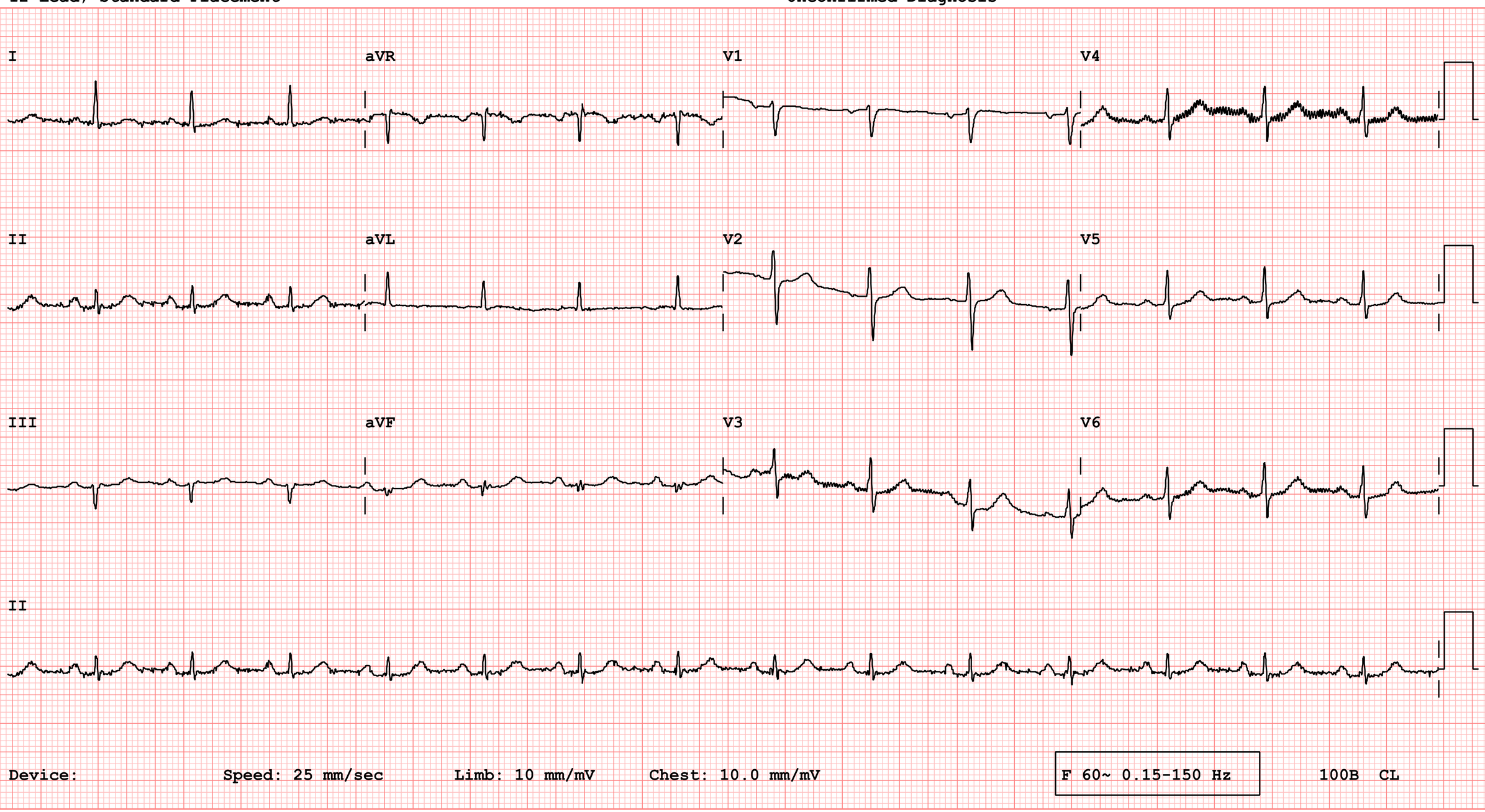
53 Years Male SRINIVASA HEART CENTRE,HNK,WGL.

Rate	88	. SINUS RHYTHM.....normal P axis, V-rate 50- 99
RR	682	. POSTERIOR INFARCT, ACUTE (LCX).....ST<-0.1 V1-V3 or ST>.05 V7-V9
PR	169	. ARTIFACT IN LEAD(S) aVL,V2,V4 AND BASELINE WANDER IN LEAD(S) V2,V3,V4,V6
QRSD	83	
QT	332	
QTcB	402	
QTcF	377	
--AXIS--		
P	72	
QRS	1	
T	67	

- ABNORMAL ECG -

>>> Acute MI <<<

12 Lead; Standard Placement Unconfirmed Diagnosis



Device: Speed: 25 mm/sec Limb: 10 mm/mV Chest: 10.0 mm/mV F 60~ 0.15-150 Hz 100B CL P?